# **AMYLOIDOSIS**

Edited by Dali Feng

INTECH

# Contents

## Preface VII

Section 1	History and Clinical Diagnosis and Typing 1
Chapter 1	"Amyloid" — Historical Aspects 3 Maarit Tanskanen
Chapter 2	Diagnosis of Amyloidosis 25 Cezar Augusto Muniz Caldas and Jozélio Freire de Carvalho
Chapter 3	Cardiac Amyloidosis: Typing, Diagnosis, Prognosis and Management 33 Glenn K. Lee, DaLi Feng, Martha Grogan, Cynthia Taub, Angela Dispenzieri and Kyle W. Klarich
Chapter 4	Dialysis-Related Amyloidosis: Pathogenesis and Clinical Features in Patients Undergoing Dialysis Treatment 67 Suguru Yamamoto, Junichiro James Kazama, Hiroki Maruyama and Ichiei Narita
Chapter 5	Ocular Presentations of Amyloidosis 85 Hesam Hashemian, Mahmoud Jabbarvand, Mehdi Khodaparast, Elias Khalilipour and Hamid Riazi Esfehani
Section 2	The Mechanism of the Disease 111
Chapter 6	Transthyretin-Related Amyloidoses: A Structural and Thermodynamic Approach 113 Estefania Azevedo, Priscila F. Silva, Fernando Palhano, Carolina A. Braga and Debora Foguel

Chapter 7 Anti-Cytokine Therapy for AA Amyloidosis 131
Keisuke Hagihara, Syota Kagawa, Yuki Kishida and Junsuke
Arimitsu

Section 3 The Advancement of Therapy 153

Chapter 8 Treatment of End Stage Heart Failure Related to Cardiac Amyloidosis 155

Tal Hasin, Eugenia Raichlin, Angela Dispenzieri and Sudhir Kushwaha

Chapter 9 Diagnosis and Treatment of AA Amyloidosis with Rheumatoid Arthritis: State of the Art 187
Takeshi Kuroda, Yoko Wada and Masaaki Nakano

Chapter 10 Therapeutic Strategies in Amyloid A Amyloidosis Secondary to Rheumatoid Arthritis 213
Tadashi Nakamura

Prε

Amy amyl cases that mon. type, type dary Dial incr€ vide: deac Unfo tient miss bool beco tic d nosi I wc

> on t amy care I wc end stuc tors zo, becc for!

Annual Rentation: the (2012)., 31,

dorf F. Imngle-center 4-72.

therapy in leart failure

# Diagnosis and Treatment of AA Amyloidosis with Rheumatoid Arthritis: State of the Art

Takeshi Kuroda, Yoko Wada and Masaaki Nakano

Additional information is available at the end of the chapter

http://dx.doi.org/10.5772/54332

#### 1. Introduction

Amyloidosis is a term applied to a heterogeneous group of rare diseases characterized by extracellular deposition of amyloid, causing target-organ dysfunction and a wide range of clinical symptoms [1]. These symptoms depend on the organ involved, and include nephrotic syndrome, hepatosplenomegaly, congestive heart failure, carpal tunnel syndrome, gastrointestinal (GI) symptoms and macroglossia [2]. Amyloidosis is classified clinically into several types depending on the precursor of the amyloid fibril. The disease involves amyloid fibrils formed in vivo by more than 25 different types of protein [3]. Reactive amyloid A (AA) amyloidosis is the representative systemic condition that develops in patients with chronic inflammatory diseases such as rheumatoid arthritis (RA), juvenile idiopathic arthritis, ankylosing spondylitis, inflammatory bowel disease, familial periodic fever syndrome, and chronic infections [4,5,6,7]. In some parts of the world, heredofamilial causes and infections are responsible for a larger proportion of cases of AA amyloidosis. In Turkey, familial Mediterranean fever (FMF) is the cause of more than 60 percent of cases [8]. Other conditions that may be associated with AA amyloidosis include neoplasms, particularly renal cell carcinoma [9], non-Hodgkin lymphoma [10], Castleman's disease [11], and cystic fibrosis [12]. Therapy with biologic agents including anti-tumor necrosis factor (anti-TNF) and anti-interleukin-6 (IL-6) is now employed routinely for the management of RA in patients for whom traditional disease-modifying antirheumatic drugs (DMARDs) have failed. In parallel with this shift of treatment strategy, the treatment of amyloidosis has also changed. Recently, we have revealed that the use of biologic agents for these patients can reduce the risk of death [13]. This article discusses current concepts of AA amyloidosis occurring mainly secondarily to RA, and addresses various strategies for prophylaxis, diagnosis, and therapy of this important complication in the light of changes in clinical management, especially hemodialysis (HD).



© 2013 Kuroda et al.; licensee InTech. This is an open access article distributed under the terms of the Creative Commons Attribution License (http://creativecommons.org/licenses/by/3.0), which permits unrestricted use, distribution, and reproduction in any medium, provided the original work is properly cited.

#### 2. Prevalence

Epidemiological data for AA amyloidosis, extrapolated from autopsy records in Western nations, has indicated that its prevalence varies from about 0.5% to 0.86% according to environmental risk factors and geographic clustering [14,15]. The incidence of AA amyloidosis in RA is still undefined, but is considered to be underestimated. In Europe, 5- 20% of patients with RA develop amyloidosis, the highest incidence being in Finland [16], where reevaluation of autopsy materials for the period 1952-1991 yielded a 30% incidence of AA amyloidosis compared with a figure of 18% detected by routine testing, indicating that a significant proportion of cases may not be detected by standard histologic analysis [17]. Japanese autopsy reports have revealed that about 30% of autopsied RA patients have amyloid deposits [18]. Some Japanese medical centers have reported the incidence of amyloidosis in consecutive patients undergoing GI biopsy. The frequency of amyloidosis in RA has been reported to vary between 5% and 13.3% in cases confirmed by biopsy, and from 14% to 26% in cases confirmed at autopsy [19,20,21,22]. More than 95% of patients with AA amyloidosis are considered to have renal involvement, end-stage kidney disease (ESKD) being found in 10% of cases at the time of diagnosis [23]. Although the subclinical phase of AA amyloidosis is defined by the formation of amyloid deposits in tissue without any clinical manifestation, it is very difficult to distinguish between the clinical and subclinical phases. Obviously, it is difficult to evaluate the natural history of amyloid deposition and to know the length of this phase and its final outcome. In contrast, the prevalence of clinical amyloidosis is likely to be lower; at least half of amyloidosis patients have subclinical disease, and AA amyloidosis is clinically overt in only 25-50%, even after longer periods of follow-up sampling. Considering this discrepancy between the prevalence rates of clinical and subclinical AA amyloidosis, the wide variation in the prevalence of AA amyloidosis secondary to RA may be due partly to marked geographic differences worldwide, possibly including genetic factors, and to the lack of unified statistical studies of AA amyloidosis among races and districts. In view of these factors, the prevalence of AA amyloidosis associated with RA is probably higher than that estimated so far.

# 3. Pathogenesis of amyloid fibril formation and genetic background

Precise details of the mechanism of amyloid fibril formation are unknown, and may differ among the various types of amyloid [24, 25]. Factors that contribute to fibrillogenesis include a variant or unstable protein structure, extensive beta-conformation of the precursor protein, association with components of the serum or extracellular matrix, and physical properties including the pH of the tissue site. Extracellular matrix components include the amyloid P component, amyloid enhancing factor (AEF), apolipoprotein E (ApoE), and glycosaminoglycans (GAGs). Amyloidosis is classified clinically into several types according to the precursor of the amyloid fibril and the type of amyloid fibril protein. Any complete definition of amyloidosis includes the amyloid fibril protein precursor, the protein type or variant, and the clinical setting at diagnosis [3]. AA amyloidosis complicates many chronic inflammatory diseases and has been s neously in best-know tain geneti murine m sulfate pro been detec developm tion of SA. macropha peptides ii sis is cause fragment : tional regi tein (HDL responsivment of A condition: eases that RA. In RA due to ele lated with These me times reac amyloido: amyloido: SAA poly include ac of these go SAA4 do€ and SAA2 trahepatic IL-6, tum factors, no proteins, a predomir strongly i ease activ cause this has three. at position of these a amyloido lestern naig to envinyloidosis 20% of pa-[6], where nce of AA that a sig-[17]. Japae amyloid loidosis in has been 4% to 26% nyloidosis g found in nyloidosis ufestation, ously, it is igth of this ikely to be loidosis is Consideramyloidoay be due ictors, and ts. In view bly higher

# nd

may differ s include a protein, asperties inamyloid P aminoglyprecursor of amyloithe clinical

seases and

has been studied most widely in experimental animal models. AA amyloid also occurs spontaneously in various animal species, and can be induced by chronic inflammatory stimuli. The best-known model of this disease is amyloid induction by injection of casein/azocasein in certain genetically susceptible strains of mice. AA fibril formation can be accelerated by an AEF in murine models present at high concentration in the spleen, by basement membrane heparan sulfate proteoglycan, or by seeding with AA or heterologous fibrils [26,27] (AEF has not yet been detected in humans). Therefore, sustained overproduction of SAA is a prerequisite for the development of AA amyloidosis. The mechanism of amyloidosis is initiated by overproduction of SAA as a consequence of acute and chronic inflammation. Next, SAA is internalized by macrophages, followed by intracellular proteolysis, and subsequent release of amyloidogenic peptides into the extracellular space, apparently preceding fibril formation [28]. AA amyloidosis is caused by organ deposition of AA fibrils, which are formed from an N-terminal cleavage fragment of SAA [29]. SAA is a 104-amino-acid protein produced in the liver under transcriptional regulation by proinflammatory cytokines, and transported by a high-density lipoprotein (HDL), HDL3, in plasma [30,31,32,33]. SAA is encoded by a family of SAA genes, which are responsive to proinflammatory cytokines [34,35]. A major factor responsible for the development of AA amyloidosis is increased synthesis and subsequent degeneration of SAA under conditions of chronic inflammation. AA amyloidosis is a rare but serious complication of diseases that stimulate a sustained and substantial acute-phase response, and foremost of which is RA. In RA, there is increased synthesis of SAA accompanied by inflammation, which may be due to elevated levels of proinflammatory cytokines. The increased cytokine levels are correlated with synovitis, which may stimulate synoviocytes to produce SAA [28,36,37] (Figure 1). These mechanisms lead to elevated levels of SAA in joint fluid relative to serum [37], sometimes reaching up to 1,000 times the baseline level [23], thus facilitating the development of AA amyloidosis. However, a high concentration of SAA alone is not sufficient for development of amyloidosis. Several genetic factors have been evaluated, and recent studies have focused on SAA polymorphism as a genetic background factor linked to amyloidogenesis. Allelic variants include acute phase SAAs (SAA1 and SAA2) and SAA4, and post-translational modifications of these gene products. SAA3 is a pseudogene with no product, and the serum concentration of SAA4 does not change during an acute-phase response [31]. The acute-phase proteins SAA1 and SAA2 are apolipoproteins, primarily associated with specific HDL, and are expressed extrahepatically in the absence of HDL [38]. SAA1 and SAA2 are inducible by interleukin (IL)-1, IL-6, tumor necrosis factor (TNF)-alpha, lipopolysaccharide (LPS), and several transcription factors, notably SAA activating factor (SAF-1) [39,40]. Both SAA1 and SAA2 are polymorphic proteins, and amyloid fibrils are considered to be formed in tissues from both SAAs1 and 2, but predominantly from SAA1 in humans [41]. Synthesis of amyloid protein from SAAs1 and 2 is strongly induced by inflammatory cytokines such as IL-6 in the liver, in parallel with the disease activity of RA [42]. SAA1 is the most important precursor for tissue AA deposition, because this isotype is predominant in plasma, and AA proteins are derived largely from it. SAA1 has three alleles, designated SAA1.1, SAA1.3, and SAA1.5, defined by amino acid substitutions at positions 52 and 57 of the molecule [3]. SAA2 has two alleles, SAA2.1 and 2.2. The frequency of these alleles varies among populations, and may be associated with the occurrence of AA amyloidosis in diseases such as RA, and also with the level of SAA in blood, efficacy of clear-

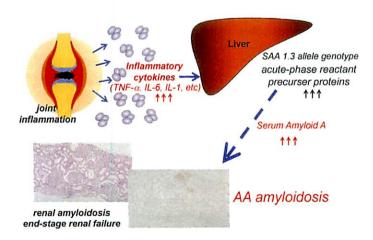

**Figure 1. Pathogenesis of AA amyloidosis secondary to RA.** RA begins with joint synovitis, and serum amyloid A protein (SAA) is synthesized in the liver chiefly as a result of stimulation with proinflammatory cytokines. Genetic background factors such as the SAA 1.3 allele genotype are a risk factor for amyloidosis. Amyloid fibrils are deposited in tissues of various organs, leading to organ failure. TNF-alpha: tumor necrosis factor-alpha, IL-6: interleukin-6, IL-1: interleukin-1, SAA1.3: one of the SAA1 gene polymorphisms.

#### 4. Diagn

A cohort st (16.3%)[6]velops pro blood test chronic in elevated le cause mos diagnosis treatment sensitivity nal gland, and ginį [62,63,64,6 involveme diagnostic ly affected the metho for screen cialty cons fects [61]. should as mended b patient se [19,63]. Th tine than i related wi renal amy the amour itive areas opsy of th organs. M ever, such In such ca opsy is co suspected ommende mation be suggestec can somet porosis, o patients. 1

rerity, and risk fac-While the e subjects, e associa-**I/C** single A amyloipulations ietic backition [30]. ent of AA including et of amyidosis asn viewed: natoxylin nyloid fide and of along the exhibit a e done by

amyloid A netic back-≥posited in -6, IL-1: in-

## 4. Diagnosis

A cohort study of patients with RA has shown that deposits of fat AA fibrils are not uncommon (16.3%) [61]. Any patient with long-standing active inflammatory disease, such as RA, who develops proteinuria or intractable diarrhea must first be investigated for AA amyloidosis. No blood test is specially diagnostic for amyloidosis. Results of tests confirming the presence of chronic inflammatory disease, such as an increased erythrocyte sedimentation rate (ESR), or elevated levels of C-reactive protein (CRP) and SAA, are not necessarily discriminatory because most patients with chronic inflammation do not develop amyloidosis. The next step for diagnosis is to perform a biopsy and histopathological examination. In order to begin intensive treatment as early as possible before organ function worsens, it is important to choose a highsensitivity biopsy site and employ a safe technique. In general, subcutaneous fat, spleen, adrenal gland, liver, labial salivary gland, and sites in the alimentary canal ranging from the tongue gingiva to the rectum, are frequent sites of AA amyloid [62,63,64,65,66,67,68,69,70,71]. Many non-invasive techniques are useful for assessing organ involvement, but cannot establish whether the findings are related to amyloid. The definitive diagnostic test is biopsy of either an accessible tissue expected to contain amyloid, or a clinically affected organ. GI, rectal and subcutaneous fat biopsies are the procedures of choice, because the methodology is simple [19,72,73,74]. Aspiration biopsy of abdominal fat is recommended for screening in outpatient clinics because it is easy to perform in that setting, requires no specialty consultation or technical experience, has a high yield, and results in only minimal side effects [61]. As experience has shown that the amount of amyloid in fat tissue is low, the operator should aspirate as large a sample as possible. If possible, GI and rectal biopsies are also recommended because their sensitivity is high and they can also be performed at hospitals in an outpatient setting. Generally, the GI is a more sensitive site for biopsy than subcutaneous fat [19,63]. The detection rate is higher in the duodenal bulb and second portion of the small intestine than in the stomach. Additionally, the incidence of amyloidosis in GI biopsies is highly correlated with that in renal biopsies [20]. If GI biopsy reveals amyloid deposition, the presence of renal amyloidosis should be considered [20]. However, a more recent study has revealed that the amounts of amyloid deposition in GI and renal biopsies are not correlated. GI amyloid-positive areas are larger than renal amyloid-positive areas [75]. If a fat biopsy proves negative, biopsy of the clinically involved site is suggested for patients with a limited number of affected organs. More organ-specific biopsies, such as heart, kidney and liver, are recommended. However, such biopsy sites carry a relatively higher risk than GI, rectal or subcutaneous fat biopsies. In such cases, clinicians should weigh the risks and benefits of biopsy. In Japan, however, GI biopsy is commonly performed for screening, rather than fat biopsy. If amyloidosis is strongly suspected clinically in association with marked inflammation, annual screening biopsy is recommended. However, it should be considered that rheumatologist put treatment for inflammation before organ biopsies. The many reports of renal biopsy results for RA patients have suggested that renal amyloidosis is the most serious complication. In RA patients, renal biopsy can sometimes be hazardous because of difficulties in maintaining a fixed body position, osteoporosis, or advanced age [76]. Renal involvement tends to determine the clinical course in such patients. Renal biopsy can also reveal underlying renal disorders such as mesangial prolifera-

tive glomerulonephritis (MesPGN), membranous nephropathy (MN), and thin basement membrane disease (TBMD). Pathological information on such underlying conditions is sometimes very important for the treatment of concomitant amyloidosis. Amyloid cardiomyopathy and autonomic neuropathy have been extremely rare in previously reported series [68], but should be keep in mind when interpreting biopsy results. The third step is histological diagnosis of amyloidosis, which can be established by light microscopy using special staining for amyloid. Alkaline Congo red has long been the standard method of staining for amyloid [57,58, 65]. Deposits of amyloid bind Congo red and exhibit apple-green birefringence when viewed by polarization light microscopy. This provides definitive diagnosis of amyloidosis. However, Dylon stain is more sensitive, and is therefore more useful for the detection of small amounts of amyloid [70, 71]. The use of Dylon stain, also known as direct fast scarlet, has recently become more popular. However, it requires more careful observation because of a tendency for overstaining (Figure 2). Thioflavin T is also more sensitive than Congo red, but less specific [77,78,79]. Although it yields a more intense fluorescent reaction, over-staining often hinders accurate diagnosis. If biopsy samples show a positive reaction, the type of amyloidosis should then be determined. Immunohistochemistry with fluorescent antibodies specific for precursor proteins, such as light chain lambda, kappa, SAA, etc., is a reliable diagnostic complement. Additional testing of serum and urine samples for monoclonal immunoglobulins, and of serum for free light chains, should be performed to exclude AL amyloidosis. Amino acid sequencing and mass spectroscopy of amyloid deposits have been utilitized to identify the precursor protein in some cases, but these techniques are not used routinely. Electron microscopy demonstrates straight, unbranched amyloid fibrils 8 to 10 nm in width. Scintigraphy using radiolabeled SAP can identify the distribution of amyloid, and provide an estimate of the total body burden of fibrillar deposits [80]. SAP scintigraphy provides for a good tool for noninvasive diagnosis and for evaluation of the response to therapy over time [23]. The fourth step is to initiate treatment. If AA amyloid is revealed in any organ, the treatment should be focused on systemic amyloidosis, while giving due attention to any underlying chronic inflammatory diseases. If AA amyloidosis is related to tuberculosis or FMF, treatment of these underlying diseases should also be started. It is important to introduce specific therapies for individual diseases in such cases.

# 5. Quantification of amyloid deposition from biopsy specimens

Amyloidosis is usually diagnosed by histological examination of biopsy samples. However, its quantitative evaluation can be difficult. Some previous studies have tried to clarify the correlation between amyloid load and clinical features, and some trials of image analysis of GI biopsy and/or renal biopsy specimens have been attempted. Amyloid-positive areas in such biopsy specimens were determined on Congo-red-stained sections. One whole-tissue section was photographed, and then the borders of the amyloid-positive areas were traced, excluding any tissue-free spaces. Several studies have examined correlations between amyloid load and clinical parameters, and amyloid load in both GI and renal biopsy specimens were found to be highly correlated with kidney function [75,81,82]. Recently, some studies have also by needle ples is use Additiona of patient load refle

Figure 2. H Dylon stain thin amyloid

basement s is someayopathy [68], but ıl diagnoining for id [57,58, n viewed lowever, nounts of y become for over-; specific 1 hinders is should recursor nent. Adof serum quencing rsor prodemonng radiootal body 'asive diis to inicused on itory disying dis-

lowever, arify the alysis of areas in le-tissue e traced, en amyecimens studies

dividual

have also employed SAA measurements from GI biopsy samples or abdominal fat obtained by needle aspiration to quantify AA [83, 84, 85]. Such quantification of AA from biopsy samples is useful for screening of AA amyloidosis and can be used for follow-up of the disease. Additionally, amyloid load in fat tissue reflects disease severity and can predict the survival of patients with the use of a grading system [86]. These reports have suggested that amyloid load reflects organ damage or disease severity.

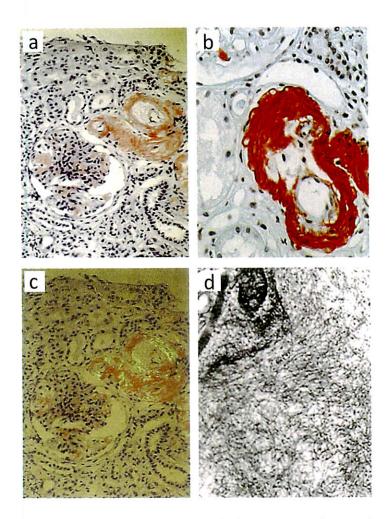

**Figure 2. Histological diagnosis of renal amyloidosis.** Amyloid substance is reactive with Congo red stain (a) and Dylon stain (b), and shows apple-green fluorescence under a polarizing microscope (c). Electron microscopy shows thin amyloid fibrils with a diameter of about 10 nm in AA and AL amyloidosis

The clinical features of amyloidosis are compatible with the infiltration of amyloid deposits. AA amyloidosis is a serious disease with a significant mortality due to ESKD, heart failure, bowel perforation, or GI bleeding [72,85]. Common clinical features of AA amyloidosis include proteinuria, loss of kidney function, and GI disorders. A clinical diagnosis of amyloidosis is usually suspected if proteinuria, renal insufficiency, or intractable diarrhea is present. Attention should also be paid to long-lasting and high inflammatory disease activity. Although AA amyloid can sometimes be detected in patients with arthritis in the absence of other clinical features, the clinical importance of such "silent" deposits remains to be determined. Renal involvement is a well-known complication of amylodiosis with RA. It is usually manifested as proteinuria or nephrotic syndrome with a variable degree of renal impairment that may progress to ESKD. If proteinuria worsens to about 0.5 g/day, amyloidosis should be suspected even if other reasons are plausible. In RA, several underlying renal disorders accompanying renal amyloidosis have been observed [87], including MesPGN, MN, TBMD, and interstitial nephritis [87]. Crescentic glomerulonephritis is a rare underlying disease in RA patients, and can result in rupture of the fragile glomerular basement membrane due to amyloid deposition [88]. Usually, MesPGN and interstitial nephritis are associated with mild to moderate proteinuria, and MN with severe proteinuria. TBMD shows no proteinuria, and usually hematuria alone is evident. Histological investigation frequently demonstrates renal amyloidosis concomitant with these underlying diseases [87]. In renal tissue, primary amyloid deposition may be limited to the blood vessels or tubules. Such patients present with renal failure but little or no proteinuria [89]. These deposits lead to narrowing of the vascular lumina [90]. Glomerular deposits are more common, and are associated with a poor renal outcome in patients with AA amyloidosis associated with RA. One report has described that 27 patients with renal amyloidosis due to RA had glomerular deposits, and that 85% of them showed progression to ESRD during a five-year observation period. However, patients with vascular and tubular amyloid deposits showed no deterioration of kidney function [91]. Such patients with vascular and tubular amyloid deposits usually present with slowly progressive chronic kidney disease with little or no proteinuria, and their prognosis appears to be more favorable [91]. Several studies have demonstrated a relationship between kidney function parameters and histopathological findings in patients with RA. The area of amyloid deposition in renal biopsy specimens was highly correlated with kidney function [81]. Additionally, if amyloid deposits in renal biopsy specimens progressed to some extent, the deterioration of kidney function became irreversible [82]. Because there are currently no methods for correlating the results of renal amyloid biopsy with outcome or therapeutic results, the clinical value of such investigations is still unclear. Standardization of renal amyloid biopsy parameters has been attempted, including biochemical classification, histopathologic classification, scoring of renal amyloid deposition, and association with other histopathologic lesions and grading [92]. The kidneys are usually enlarged slightly when nephrotic, but show a decrease in size as ESKD ensues. GI symptoms, such as alternating periods of constipation and diarrhea or bleeding, may frequently suggest early localization of amyloid deposits and warrant further investigation. Abdominal distention and appetite lo common re albuminen micro-poly deposition and this is volvement of patients atomegaly system, an small amo AL amylo tracardiac tion with considered tion [98]. 1 loidosis is failure is 1 [99]. Restr Hypertens ESKD. Op to amyloid musculosl amyloid c ment is a. vides a co

#### 7. Mana

Clinicians with chromarkers of urinalysis increases deposits [arrhea or investigat positive to characteriare stable that AA

I deposits. art failure, oidosis inof amyloiiarrhea is ase activine absence 3 to be deι RA. It is f renal imnyloidosis renal dis-2GN, MN, rlying disnembrane associated vs no prointly demnal tissue, h patients narrowing iated with report has osits, and iod. Howon of kidly present heir proglationship with RA. ith kidney gressed to : there are atcome or ardization classificaation with d slightly h as alterırly locali-

ntion and

appetite loss are also frequently observed. Diminished peristalsis and malabsorption are common results of amyloid deposition, and can lead to nausea, vomiting, diarrhea, or hypoalbuminemia [93]. Endoscopy may demonstrate erosion, ulceration, mucosal weakness, or micro-polyposis, but sometimes no abnormality is evident in patients with mild amyloid deposition [64,94]. Fatal pancreatitis can sometimes occur at the end-stage of renal disease, and this is due to vascular obstruction by amyloid deposits in the pancreas [95]. Liver involvement can be manifested as weight loss, fatigue, and abdominal pain. About one-fourth of patients with amyloidosis have hepatic disease. Clinical signs may include only mild hepatomegaly with elevation of the serum alkaline phosphatase level [96]. In the cardiovascular system, amyloid deposition is limited to the heart. In cases of unexplained heart failure, only small amounts of amyloid deposition are observed around the vascular walls. In contrast, in AL amyloidosis, massive cardiac involvement is invariably evident. In AL amyloidosis, intracardiac thrombosis and embolism are frequently observed in those with arterial fibrillation with cardiac amyloidosis [97]. For these patients, anticoagulation therapy should be considered for the protection of left ventricular dysfunction and atrial mechanical dysfunction [98]. Unlike the situation in AL amyloidosis, cardiac involvement in reactive AA amyloidosis is not so common, affecting only about 10% of patients, and clinically overt heart failure is usually present in the terminal phase of the disease course, in addition to ESKD [99]. Restrictive cardiomyopathy or ischemic heart disease is rarely the cause of death [100]. Hypertension is frequent, and hypotension is rare in such patients, except in those with ESKD. Optimal control of hypertension is necessary for these patients. Hypothyroidism due to amyloid deposition is sometimes observed [101]. In AA amyloidosis, involvement of the musculoskeletal system is rare. Usually, most of the symptoms are due to RA itself, and amyloid deposits do not elicit musculoskeletal symptoms. Central nervous system involvement is also unusual. Infiltration of subcutaneous fat is generally asymptomatic, but provides a convenient site for biopsy.

### 7. Management and treatment

Clinicians should remain vigilant for early signs of amyloidosis. For this purpose, patients with chronic rheumatic disorders, including those with elevated levels of inflammatory markers despite adequate symptom control by specific therapy, should undergo periodic urinalysis or assessments of 24-hour urinary protein excretion. If proteinuria exceeds 1(+) or increases to 0.5 g/day, screening for amyloidosis should be performed to search for amyloid deposits [43]. Occasionally, GI symptoms, such as alternating periods of constipation and diarrhea or bleeding, may suggest early localization of amyloid deposits and warrant further investigation. If possible, GI endoscopy is recommended, because of its diagnostic yield. If a positive biopsy result is obtained after Congo red staining, accurate immunohistochemical characterization of amyloid as the AA type is mandatory. Although isolated amyloid fibrils are stable *in vitro*, AA amyloid deposits exist in a state of dynamic turnover, which suggests that AA amyloidosis should not be regarded as an end-stage, irreversible process. Once

Control SAA synthesis	
1) Tight control of disease activity of RA	
a) DMARDs: MTX as the anchor drug	
b) Immunosupressant: cyclophosphamide, azathiopurine, tacrolimus, MMF	
c) Biologics: anti-TNF, anti-IL-6, rituximab, abatacept	
d) Tofacitinib	
e) Antifibril drug: eprosidate	
Supportive treatment	
1) Cardiac	
a) Congestive heart failure*: Salt restriction, Diuretics, antihypertensive agent	
b) Arrhythmia: Pacemaker, Automatic implantable cardiac defibrillator, antiarrythmics	
2) Renal	
a) Nephrotic syndrome: Salt restriction, Maintain dietary protein, ACE inhibiter, ARB	
b) Renal failure: Dialysis (HD, CAPD): Programmed initiation**	
3) Gastrointestinal	
a) Diarrhea: Steroid, codeine phosphate, lactate bacteria, octreotide, parenteral nutrition, anti-IL-6	
4) Others	
a) DMSO: resoluble amyloid deposits (very limited)	
b) HB carrier: Etanercept with anti-viral agents is relatively safe.	
If co-existence of renal failure, CHDF (Continuous hemodiafiltration) is effective.	
** To avid the trouble for the HD initiation, programmed initiation is recommended.	

Table 1. Treatment for AA amyloidosis. SAA serum amyloid A protein, RA rheumatoid arthritis, DMARDs diseasemodifying antirheumatic, Drugs, MTX methotrexate, MMF mycophenolate mofetil, TNF tumor necrosis factor, IL-6 interleukin-6, ACE angiotensin converting enzyme, ARB angiotensin receptor blocker, HD hemodialysis, CAPD continuous ambulatory peritoneal dialysis, DMSO dimethyl sulfoxide

amyloidosis has developed, the SAA concentration over the course of the disease represents the main factor affecting renal progression and survival [23,102]. A previous study has revealed a relationship between turnover and regression of amyloid deposits and the corresponding clinical benefit, in terms of both organ function and survival [23]. The natural history of AA amyloidosis is typically progressive, leading to organ failure and death, in patients whose underlying inflammatory disease remains active. By contrast, patients in whom the serum SAA concentration falls to within the reference range as a result of anti-inflammatory therapy show regression of amyloid deposits, stabilisation or recovery of amyloidotic organ function, and excellent long-term survival [103]. The therapeutic approach to AA involves treatment of the RA inflammatory process. It is important to control the level of SAA protein. It appears that reduction of the SAA level to less than 10 mg/L allows resorption of the depos: available, ment stra marker fo tients. The RA with I phamide, have a sii may confe [104]. In t confirmat ministered renal func sults have are requir for the or available, glycosam to preven indicated significan treatment therapeut diac amy ance bets importan blood pre amyloidc ume. Ger may be a serum Cı with crea ment of c useful [10 If patient angioten: tein. For dialysis i amyloide sudden ( planned planned tion whil the deposits and prevents further accumulation [102]. Frequent monitoring of SAA, when available, is therefore recommended in patients with AA amyloidosis as a guide to treatment strategy and follow-up. Alternatively, quantification of CRP may provide a valid marker for monitoring the effective suppression of underlying inflammation in these patients. The therapeutic strategy is shown in Table 1. It may be assumed that tight control of RA with DMARDs such as methotrexate (MTX), or immunosuppressant such as cyclophosphamide, azathioprine, tacrolimus, mycophenolate mofetil, or their combinations would have a similar impact. A small retrospective study has indicated that cyclophosphamide may confer a significant survival benefit in patients with RA and renal AA amyloidosis [104]. In that study, six of 15 patients received monthly pulse cyclophosphamide following confirmation of renal involvement. These treated patients survived longer than those administered non-alkylating drugs. Trends toward decreased proteinuria and maintenance of renal function have also been noted in patients treated with cyclophosphamide. Similar results have been confirmed in a cohort study reported from Japan [105]. Prospective studies are required to properly assess the role and toxicity of this agent in this setting. If treatments for the organ damage, such as immunosuppressive agents or anti-cytokine therapy, are unavailable, medium-dose steroid (prednisolone 10~40 mg daily) is effective. Eprodisate is a glycosaminoglycan (GAG) mimetic that binds to the GAG binding site on serum amyloid A to prevent its interaction with GAG, thus arresting amyloidosis [100]. A recent report has indicated that eprodisate is a useful antifibril compound for treatment of AA amyloidosis, significantly delaying progression to HD or ESKD [107]. When considering supplementary treatment, cardiac amyloidosis is a major therapeutic problem. Loop diuretics are the main therapeutic agents for management of volume overload. However, many patients with cardiac amyloidosis have concomitant renal amyloidosis, making it difficult to maintain a balance between edema and intravascular contraction. Antihypertensive treatment is also important. Rheumatologists should be mindful of hypertension to maintain an optimal blood pressure in treated patients. With regard to renal impairment in patients with RA and amyloidosis, the serum creatinine (Cr) level is relatively low because of reduced muscle volume. Gender, long-lasting inflammation and RA, together with a low level of serum protein, may be associated with a decrease of muscle volume, and these in turn affect the level of serum Cr. This may partly explain why the serum Cr level is not elevated in comparison with creatinine clearance (Ccr) in patients with RA-associated amyloidosis [108]. Measurement of cystatin C and calculation of the estimated glomerular filtration rate (eGFR) are also useful [109]. Even if the serum Cr level is normal, such patients may still have renal damage. If patients are in a nephrotic state, angiotensin converting enzyme (ACE) inhibitor and/or angiotensin II receptor antagonist (ARB) are effective for reducing the level of urinary protein. For patients with renal failure, dialysis is needed. The prognosis of those who require dialysis is not good, although some data suggest a survival benefit among patients with AA amyloidosis [72]. The poor prognosis of these patients is due mainly to a large number of sudden deaths immediately after introduction of HD therapy [110,111]. Additionally, unplanned initiation of HD is significantly associated with poor survival. Therefore, properly

planned initiation of HD is highly recommended. To circumvent the problem of HD initia-

tion while ensuring its safety, the procedure for planned introduction is shown in Figure 4.

represents ly has rethe correte natural ath, in pain whom in managed to AA inel of SAA

orption of

Programmed initiation of HD will improve the prognosis of patients with ESKD [112], Continuous ambulatory peritoneal dialysis (CAPD) can also be considered for patients with ESKD, as it has an advantage in preserving the functionality of the kidneys and avoiding hypotension associated with HD. However, in RA patients, disability of the hands due to chronic inflammation, and also the risk of peritonitis, should be considered [113]. Kidney transplantation has been performed successfully for a number of patients with renal failure and AA amyloidosis, but only on a very limited basis [114]. In the near future, kidney transplantation may become a recommended therapy for such patients. For treatment of GI symptoms, mostly intractable diarrhea, medium- to high-dose steroid (prednisolone 10~40 mg daily) is effective. Parenteral nutrition is also effective for this condition. Immunosuppressive therapies may be associated with serious infection in patients with amyloidosis. Advanced age is an important risk factor for infection in patients with RA. Some of the increased risk may be related to steroid usage. Additionally, such patients generally show low protein levels or hypoalbuminemia. These factors may lead to serious infection and/or opportunistic infection. It is possible that infection may exacerbate elevation of the SAA level and lead to additional organ damage. Preventive therapy against infection should always be borne in mind. Dimethyl sulfoxide (DMSO) has been proposed as a therapeutic agent for solubilization of AA deposits, and a number of patients have been treated with DMSO in an uncontrolled trial. There appeared to be salutary effects in some patients, but the accompanying body odor made the treatment unacceptable [115]. Recently, treatment with DMSO has been very limited. Earlier diagnosis of amyloidosis leads to better treatment and an improved chance of recovery.

### 8. Treatment with biologics

Recent studies have indicated the therapeutic benefit of anti-TNF or anti-IL-6 agents for AA amyloidosis secondary to inflammatory arthritides, including RA [82,103, 116, 117,118,119]. These agents strongly inhibit the production of SAA. If possible, for the treatment of reabsorption of amyloid deposits, and, possibly, recovery of target organ function, treatment with biologics has been recommended. A recent report has indicated that etanercept was effective in a patient with cardiac amyloidosis associated with RA [119]. Biologics are known to be contraindicated for patients with heart failure [120], but may be effective if the heart failure is well controlled. The anti-IL-6 agent tocilizumab has an excellent inhibitory effect on disease activity and joint destruction, and is therapeutically beneficial for the symptoms of AA amyloidosis, especially intractable diarrhea [121]. Recently, we were revealed that treatment of these patients with biologic agents can reduce risk of death. In that study, a total of 133 patients were evaluated and 52 were treated with biologics such as the anti-TNF agents infliximab and etanercept, as well as tocilizumab, with a follow-up of more than 6 years (Figure 3). However, the use of biologics may not significantly influence the HD-free survival rate [13]. Although there are no data for the effect of abatacept on AA amyloidosis, it may be effective in theory. Janus kinase inhibitor also appears to be favorable for the treatment of AA amyloidosis associated with RA [122]. Rituximab therapy also appears effective for reduction of acute-phase protein and stabilization of The use of cording to there is an ing tociliz vigilant. T infections tis B pose: aggravate TNF and have chrc cancer pa cytotoxic mended is fection (I antibody [124,125]. practice, i ment of si tecavir is:

> Figure 3. S biologic ag biologics to group than

.2]. Connts with ivoiding s due to Kidney ıl failure ≥y transat of GI ne 10~40 unosuploidosis. f the innow low d/or op-**AA** level ways be gent for 50 in an ccompa-1 DMSO d an im-

; for AA [18,119]. eabsorpvith biotive in a ontrainvell conactivity losis, espatients evaluatrcept, as e of bioe no das kinase with RA nd stabilization of kidney function and proteinuria in patients with RA-associated amyloidosis [123]. The use of biologics is not part of the conventional treatment approach, and they are chosen according to the conditions in individual patients, such as kidney and pulmonary function. If there is any risk of infection, short-acting biologics are desirable. Especially, in patients receiving tocilizumab, infection may be difficult to find, and rheumatologists therefore need to be vigilant. Treatment with biologic agents is prohibited in certain circumstances, such as severe infections or demyelinating diseases. The treatment of patients with coexisting RA and hepatitis B poses a difficult therapeutic challenge because of the risk that treatment of the RA could aggravate the hepatic disease and increase viremia. In general, the use of biologics such as anti-TNF and anti-IL-6 is contraindicated in patients who are hepatitis B virus (HBV) carriers or have chronic hepatitis B. Reactivation of HBV infection is a well-recognized complication in cancer patients with chronic HBV (hepatitis B surface antigen [HBsAg]-positive) undergoing cytotoxic chemotherapy, and prophylactic antiviral therapy before chemotherapy is recommended in such individuals. Additionally, HBV reactivation in patients with resolved HBV infection (HBsAg-negative and HBs antibody [anti-HBs]-positive and/or hepatitis B core antibody [anti-HBc]-positive) during or after cytotoxic therapy has recently been reported [124,125]. Rheumatologists also need to pay attention to HBV reactivation. However, in clinical practice, it is necessary to use anti-TNF in these patients. The existing data suggest that treatment of such patients with etanercept and tocilizmab co-administered with lamivudine or entecavir is safe [126,127].

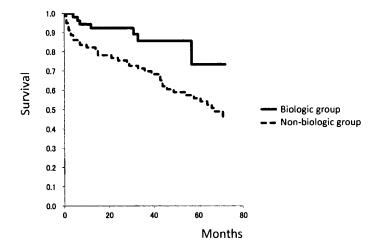

Figure 3. Survival of patients receiving biologic or non-biologic therapy. Fifty-three patients were treated with biologic agents (biologic group) and 80 patients were not (non-biologic group). Survival of patients with and without biologics treatment was assessed using the Kaplan-Meier method. Survival was significantly higher in the biologic group than in the non-biologic group (p=0.012).

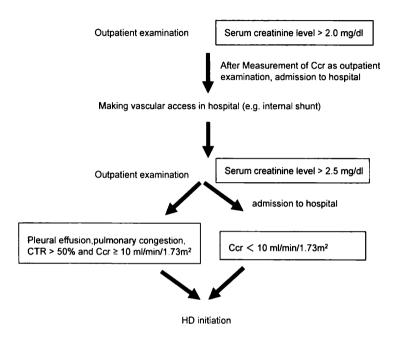

Figure 4. Program for initiation of hemodialysis. Schematic representation of the program used for our patients with end-stage kidney disease due to reactive amyloidosis associated with rheumatoid arthritis. Ccr. creatinine clearance, CTR: cardiothoracic ratio

# 9. Outcome

Survival after the diagnosis of AA amyloidosis secondary to RA seems to be 4–5 years [110,128]. Recently, however, a median survival period of more than 10 years after diagnosis has been reported [23]. Survival seems to depend on the timing of diagnosis, and this may partly explain the great individual variation in observed survival time, leading to the notion that an active diagnostic attitude for AA amyloidosis should be adopted in patients with RA. Treatment strategy is also important. Infection and renal failure are generally common causes of death in RA patients with AA amyloidosis [129,130]. A higher risk of severe infection is a substantial problem in the management of such patients. Potent immunosuppressive treatment may sometimes result in infection, and in such cases, prophylactic treatment with an antituberculosis agent is recommended. As for P. jirovecii pneumonia (PCP),prophylactic treatment is less common except for outbrake of PCP [131]. Increased production of SAA is a strong risk factor for ESKD and death, but this may be ameliorated by anti-inflammatory treatment. A relationship between SAA concentration, kidney function and whole-body amyloid burden has been revealed. Outcome has been shown to be favorable in

patients v [23]. Add: [13]. Facto and amyle disease ac follow-up kidney di important extremely rapid dec after initi indicate t the use of es is requ tor [134,1 develop c RA disea: fection ar

#### 10. Con

The best the serur toms are to confir plays a l tic admi events si ologics t routinely difficult the outco loid dep-

#### Ackno

This wor Ministry Kobe Un

our patients tinine clear-

4–5 years diagnosis this may he notion ents with common ere infectupprestreatment PCP), protoduction y anti-intion and rorable in

patients with AA amyloidosis when the SAA concentration is maintained below 10 mg/L [23]. Additionally, the use of biologics is expected improve the prognosis for these patients [13]. Factors associated with poor prognosis are well known to include age at onset of RA and amyloidosis, female gender, a reduced serum albumin concentration, ESKD, the level of disease activity including serum levels of CRP and IgG, and the SAA concentration during follow-up [130]. Steroid dosage, and markers of kidney function that are correlated with kidney disease, such as BUN, Cr, and Ccr, at the time of detection of amyloidosis are also important factors predictive of survival [110]. The results of dialysis for AA amyloidosis are extremely poor, and trouble with the initiation of HD in fact worsens the prognosis, due to a rapid decline of kidney function in the year preceding dialysis. Reported median survival after initiation of HD is more than 1 year [132], or more than 5 years [133]. These reports indicate that strict treatment and care will improve the clinical outcome. It is possible that the use of biologics may improve the HD-free survival rate, but accumulation of further cases is required. Amyloidotic cardiac involvement has been shown to be a poor prognostic factor [134,135]. Heart failure is a severe complication in these patients, who also usually develop concomitant multiple organ failure, as well as renal failure, in the later phase of the RA disease course. To improve the outcome of these patients, frequent examinations for infection and acute inflammatory reactants such as CRP and SAA are necessary.

#### 10. Conclusion

The best approach to treatment of amyloidosis is to prevent progression by controlling the serum level of SAA. In AA amyloidosis, proteinurea, renal dysfunction and GI symptoms are diagnostically informative. It is important not to overlook these symptoms, and to confirm the presence of amyloidosis by organ biopsy. Treatment with biologic agents plays a key role, especially for decreasing the production of SAA, along with prophylactic administration of anti-tuberculosis and anti-fungal agents. Monitoring of adverse events such as infection is an important part of the standard strategy associated with biologics treatment, and checks for chronic inflammatory disorders should be conducted routinely. Rheumatologists should carefully consider the use of biologics in patients with difficult background conditions such as hepatitis B. Such efforts should help to improve the outcome of patients with AA amyloidosis, achieve stabilization or regression of amyloid deposits, and prolong survival.

#### Acknowledgements

This work was supported in part by a Grant-in-Aid for scientific research from the Japanese Ministry of Health, Labor, and Welfare. The authors thank Professor Shinichi Nishi, M.D., Kobe University, for the photographs of renal tissue.

#### Author details

Takeshi Kuroda<sup>1</sup>, Yoko Wada<sup>1</sup> and Masaaki Nakano<sup>2</sup>

1 Division of Clinical Nephrology and Rheumatology, Niigata University Graduate School of Medical and Dental Sciences, Chuo-ku, Niigata City, Japan

2 Department of Medical Technology, School of Health Sciences, Faculty of Medicine, Niigata University, Chuo-ku, Niigata City, Japan

#### References

- Mueller OS. Amyloidosis. Current rheumatology diagnosis & treatment. 2nd ed. USA: Mc Graw Hill: 2007.
- [2] Kyle RA. Amyloidosis: a convoluted story. Br. J Haematol. 2001; 114(3) 529-538.
- [3] Sipe JD, Benson MD, Buxbaum JN, Ikeda S, Merlini G, Saraiva MJ, Westermark P. Amyloid fibril protein nomenclature: 2010 recommendations from the nomenclature committee of the International Society of Amyloidosis. Amyloid. 2010; 17(3-4) 101-104.
- [4] Missen GA, Taylor JD. Amyloidosis in rheumatoid arthritis. J pathol Bact. 1956;71(1) 179-192.
- [5] Scheinberg MA, Hubscher O, Morteo OG, Benson MD. Serum amyloid protein levels in south american children with rheumatoid arthritis: a co-operative study. Ann Rheum Dis.1980;39(3) 228–230.
- [6] van Eijk IC, de Vries MK, Levels JH, Peters MJ, Huizer EE, Dijkmans BA, van der Horst-Bruinsma IE, Hazenberg BP, van de Stadt RJ, Wolbink GJ, Nurmohamed MT. Improvement of lipid profile is accompanied by atheroprotective alterations in highdensity lipoprotein composition upon tumor necrosis factor blockade: a prospective cohort study in ankylosing spondylitis. Arthritis Rheum. 2009;60(5) 1324-1330.
- [7] Greenstein AJ, Sachar DB, Panday AK, Dikman SH, Meyers S, Heimann T, Gumaste V, Werther JL, Janowitz HD. Amyloidosis and inflammatory bowel disease. A 50-year experience with 25 patients. Medicine (Baltimore). 1992;71(5) 261-270.
- [8] Ensari C, Ensari A, Tümer, Ertug E. Clinicopathological and epidemiological analysis of amyloidosis in Turkish patients. Nephrol Dial Transplant. 2005;20(8) 1721-1725.
- [9] Pras M, Franklin EC, Shibolet S, Frangione B. Amyloidosis associated with renal cell carcinoma of the AA type. Am J Med. 1982;73(3) 426-428.

[10] Pis Ur an

[11] O<sub>§</sub>
M
an
m
17

[12] Sk qı M

[13] Kı M rh

[14] Si Ba

[15] H D

[16] L<sub>1</sub>

[17] K is 2(

[18] T R

[19] K A w s

[20] K N

C

2

[21] V a [10] Piskin O, Alacacioglu I, Ozkal S, Ozcan MA, Demirkan F, Hayri Ozsan G, Kargi A, Undar B. A patient with diffuse large B-cell non-Hodgkin's lymphoma and AA type amyloidosis. J BUON. 2008;13(1) 113-116.

- [11] Ogita, M, Hoshino, J, Sogawa, Y, Sawa N, Katori H, Takemoto F, Ubara Y, Hara S, Miyakoshi S, Takaichi K. Multicentric Castleman disease with secondary AA renal amyloidosis, nephrotic syndrome and chronic renal failure, remission after high-dose melphalan and autologous stem cell transplantation. Clin Nephrol. 2007; 68(3) 171-176.
- [12] Skinner, M, Pinnette, A, Travis, WD, Shwachman H, Cohen AS. Isolation and sequence analysis of amyloid protein AA from a patient with cystic fibrosis. J Lab Clin Med. 1988;112(4) 413-417.
- [13] Kuroda T, Tanabe N, Kobayashi D, Sato H, Wada Y, Murakami S, Saeki T, Nakano M, Narita I. Treatment with biologic agents improves the prognosis of patients with rheumatoid arthritis and amyloidosis. J Rheumatol. 2012;39(7):1348-1354.
- [14] Simms RW, Prout MN, Cohen AS. The epidemiology of AL and AA amyloidosis. Baillieres Clin Rheumatol 1994; 8(3) 627-634.
- [15] Hazenberg BP, Van Rijswijk MH. Where has secondary amyloid gone? Ann Rheum Dis. 2000; 59(8) 577–579.
- [16] Lender M, Wolf E. Incidence of amyloidosis in rheumatoid arthritis. Scand J Rheumatol. 1972;1(3) 109-112.
- [17] Koivuniemi R, Paimela L, Suomalinen R, Tornroth T, Leirisalo-Repo M. Amyloidosis is frequently undetected in patients with rheumatoid arthritis. Amyloid. 2008;15(4) 262–268.
- [18] Toyoshima H, Kusaba T, Yamaguchi M. Cause of death in autopsied RA patients. Rheumachi. 1993;33(3) 209-214.
- [19] Kobayashi H, Tada S, Fuchigami T, Okuda Y, Takasugi K, Matsumoto T, Iida M, Aoyagi K, Iwashita A, Daimaru Y, Fujishima M. Secondary amyloidosis in patients with rheumatoid arthritis: diagnostic and prognostic value of gastroduodenal biopsy. Br J Rheumatol. 1996;35(1) 44–49.
- [20] Kuroda T, Tanabe N, Sakatsume M, Nozawa S, Mitsuka T, Ishikawa H, Tohyama CT, Nakazono K, Murasawa A, Nakano M, Gejyo F. Comparison of gastroduodenal, renal and abdominal fat biopsies for diagnosing amyloidosis in rheumatoid arthritis. Clin Rheumatol. 2002;21(2) 123–128.
- [21] Wakhlu A, Krisnani N, Hissatia P, Aggarwal A, Misra R. Prevalence of secondary amyloidosis in Asian north Indian patients with rheumatoid arthritis. J Rheumatol. 2003;30(5) 948–951.

e School

, Niigata

2nd ed.

38.

mark P. enclature : 17(3-4)

₹56;71(1)

in levels dy. Ann

van der ned MT. in highspective ).

Gumaste e. A 50-

analysis 1725.

enal cell

- [22] Okuda Y, Takasugi K. Diagnostic and prognostic study of secondary amyloidosis complication rheumatoid arthritis. Amyloid and Amyloidosis. Parthenon Publishing Group. New York. 1998.
- [23] Lachmann HJ, Goodman HJ, Gilbertson JA, Gallimore JR, Sabin CA, Gillmore JD, Hawkins PN. Natural history and outcome in systemic AA amyloidosis. N Engl J Med. 2007;356(23) 2361-2371.
- [24] Bolloti V, Mangione P, Merline G. Immunoglobulin light chain amyloidosis the archtype of structural and pathologic variability. J Struct Biol. 2000;130(2-3) 280-289.
- [25] Lansbury PT. Evolition of amyloid:What normal protein foldint may tell us about fibrinogenesis and disease. Proc Natl Acad Sci USA. 1999;96(7) 3342-3344.
- [26] Westermark GT, Westermark P. Serum amyloid A and protein AA: molecular mechanisms of a transmissible amyloidosis. FEBS Letter. 2009;583(16) 2685-2690.
- [27] Yoshida T, Zhang P, Fu X, Higuchi K, Ikeda S. Slaughtered aged cattle might be one dietary source exhibiting amyloid enhancing factor activity. Amyloid. 2009;16(1) 25-31.
- [28] Röcken C, Menard R, Bühling F, Vöckler S, Raynes J, Stix B, Krüger S, Roessner A, Kähne T. Proteolysis of serum amyloid A and AA amyloid proteins by cysteine proteases: cathepsin B generates AA amyloid proteins and cathepsin L may prevent their formation. Ann Rheum Dis. 2005;64(6) 808-815.
- [29] Cunnane G. Amyloid precursors and amyloidosis in inflammatory arthritis. Curr Opin Rheumatol. 2001;13(1) 67–73.
- [30] Malle E, Steinmetz A, Raynes JG. Serum amyloid A (SAA): an acute phase protein and apolipoprotein. Atherosclerosis. 1993;102(2) 131–146.
- [31] Uhlar CM, Whitehead AS. Serum amyloid A, the major vertebrate acute-phase reactant. Eur J Biochem. 1999;265(2) 501–523.
- [32] Gallo G, Wisniewski T, Choi-Miura NH, Ghiso J, Frangione B. Potential role of apolipoprotein-E in fibrillogenesis. Am J Pathol. 1994;145(3) 526–530.
- [33] Marhaug G, Husby G. Serum amyloid A protein in high density lipoprotein fraction of human acute phase serum. Lancet. 1982;2(8313) 1463.
- [34] Kelly JW. Alternative conformations of amyloidogenic proteins govern their behavior. Curr Opin Struct Biol. 1996; 6(1) 11-17.
- [35] Dobson CM. Protein folding and disease: a view from the first Horizon Symposium. Nat Rev Drug Discov. 2003:2(2) 154-160.
- [36] Vallon R, Freuler F, Desta-Tsedu N, Robeva A, Dawson J, Wenner P, Engelhardt P, Boes L, Schnyder J, Tschopp C, Urfer R, Baumann G. Serum amyloid A (apoSAA) expression is up-regulated in rheumatoid arthritis and induces transcription of matrix metalloproteinases. J Immunol. 2001;166(4) 2801-2807.

[37] Ra sei eri sic

[38] O' of as ar

[39] Th lo: he

[40] Rasc si:

[41] Tl dı S*i* 

[42] N S<sub>2</sub> to

[43] O de 14

[44] B.

[45] B n 5:

[46] X n

[47] N L S d

[48] L d nyloidosis ublishing

lmore JD, N Engl J

the arch-289.

; about fi-

lar mech-

ht be one 2009;16(1)

essner A, teine pro-/ prevent

itis. Curr

e protein

nase reac-

of apoli-

a fraction

ir behav-

nposium.

elhardt P, SAA) exof matrix

- [37] Ray A, Schatten H, Ray BK. Activation of Sp1 and its functional co-operation with serum amyloid A-activating sequence binding factor in synoviocyte cells trigger synergistic action of interleukin-1 and interleukin-6 in serum amyloid A gene expression. J Biol Chem. 1999;274(7) 4300-4308.
- [38] O'Hara, R, Murphy, EP, Whitehead, AS, FitzGerald O, Bresnihan B. Local expression of the serum amyloid A and formyl peptide receptor-like 1 genes in synovial tissue is associated with matrix metalloproteinase production in patients with inflammatory arthritis. Arthritis Rheum. 2004; 50(6) 1788-1799.
- [39] Thorn, CF, Lu, ZY, Whitehead, AS. Regulation of the human acute phase serum amyloid A genes by tumour necrosis factor-alpha, interleukin-6 and glucocorticoids in hepatic and epithelial cell lines. Scand J Immunol. 2004;59(2) 152-158.
- [40] Ray, A, Shakya, A, Kumar, D, Benson MD, Ray BK. Inflammation-responsive transcription factor SAF-1 activity is linked to the development of amyloid A amyloidosis. J Immunol. 2006; 177(4) 2601-2609.
- [41] Thorn CF, Whitehead AS. Differential glucocorticoid enhancement of the cytokinedriven transcriptional activation of the human acute phase serum amyloid A genes, SAA1 and SAA2. J Immunol. 2002;169(1) 399-406.
- [42] Nakamura T, Higashi S, Tomoda K, Tsukano M, Baba S, Shono M. Significance of SAA1.3 allele genotype in Japanese patients with amyloidosis secondary to rheumatoid arthritis. Rheumatology (Oxford). 2006;45(1) 43-49.
- [43] Obici, L, Raimondi, S, Lavatelli, F, Bellotti V, Merlini G. Susceptibility to AA amyloidosis in rheumatic diseases: a critical overview. Arthritis Rheum. 2009; 61(10) 1435-1440.
- [44] Baba S, Takahashi T, Kasama T, Fujie M, Shirasawa H. Identification of two novel amyloid A protein subsets coexisting in an individual patient of AA-amyloidosis. Biochim Biophys Acta. 1992;1180(2) 195–200.
- [45] Baba S, Takahashi T, Kasama T, Shirasawa H. A novel polymorphism of human serum amyloid A protein, SAA1 gamma, is characterized by alanines at both residues 52 and 57. Arch Biochem Biophys. 1993;303(2) 361–366.
- [46] Xu Y, Yamada T, Satoh T, Okuda Y.. Measurement of serum amyloid A1 (SAA1), a major isotype of acute phase SAA. Clin hem Lab Med. 2006;44(1) 59–63.
- [47] Moriguchi M, Terai C, Koseki Y, Uesato M, Nakajima A, Inada S, Nishinarita M, Uchida S, Nakajima A, Kim SY, Chen CL, Kamatani N. Influence of genotypes at SAA1 and SAA2 loci on the development and the length of latent period of secondary AA-amyloidosis in patients with rheumatoid arthritis. Hum Genet. 1999;105(4) 360–366.
- [48] Utku U, Dilek M, Akpolat I, Bedir A, Akpolat T. SAA1 alpha/alpha alleles in Behcet's disease related amyloidosis. Clin Rheumatol. 2007;26(6) 927–929.

- [49] Yamada T, Okuda Y, Takasugi K, Wang L, Marks D, Benson MD, Kluve-Beckerman B. An allele of serum amyloid A1 associated with amyloidosis in both Japanese and Caucasians. Amyloid. 2003;10(1) 7–11.
- [50] Nakamura T. Amyloid A amyloidosis secondary to rheumatoid arthritis: an uncommon yet important complication. Curr Rheumatol Rev. 2007;3(3) 231-241.
- [51] Baba S, Masago SA, Takahashi T, Kasama T, Sugimura H, Tsugane S, Tsutsui Y, Shirasawa H. A novel allelic variant of serum amyloid A, SAA1gamma: genomic evidence, evolution, frequency, and implication as a risk factor for reactive systemic AA-amyloidosis. Hum Mol Genet. 1995;4(6) 1083-1087.
- [52] Moriguchi M, Kaneko H, Terai C, Koseki Y, Kajiyama H, Inada S, Kitamura Y, Kamatani N. Relative transcriptional activities of SAA1 promoters polymorphic at position -13T(T/C): potential association between increased transcription and amyloidosis. Amyloid. 2005;12(1) 26-32.
- [53] Ajiro J, Narita I, Sato F, Saga D, Hasegawa H, Kuroda T, Nakano M, Gejyo F. SAA1 gene polymorphisms and the risk of AA amyloidosis on Japanese patients with rheumatoid arthritis. Mod Rheumatol. 2006;16(5) 294-299.
- [54] Hasegawa H, Nishi S, Ito S, Saeki T, Kuroda T, Kimura H, Watababe T, Nakano M, Gejyo F, Arakawa M. High prevalence of serum apolipoprotein E4 isoprotein in rheumatoid arthritis patients with amyloidosis. Arthritis Rheum. 1996;39(10) 1728-1732.
- [55] Coker AR, Purvis A, Baker D, Pepys MB, Wood SP. Molecular chaperone properties of serum amyloid P component. FEBS Letter. 2000;473(2) 199–202.
- [56] Okuda Y, Yamada T, Matsuura M, Takasugi K, Goto M. Ageing: a risk factor for amyloid A amyloidosis in rheumatoid arthritis. Amyloid. 2011;18(3) 108-111.
- [57] Elghetany MT, Saleem A, Barr K. The Congo red stain revisited. Ann Clin Lab Sci. 1989;19(3) 190-195.
- [58] Puchtler H, Waldrop FS, Meloan SN. A review of light, polarization and fluorescence microscopic methods for amyloid. Appl Pathol. 1985;3(1-2) 5-17.
- [59] Shirahama T, Cohen AS. High-resolution electron microscopic analysis of the amyloid fibril. J Cell Biol. 1967;33(3) 679-708.
- [60] Sipe JD, McAdam KP, Torain BF, Glenner GG. Conformational flexibility of the serum amyloid precursor SAA. Br J Exp Pathol. 1976;57(5) 582-592.
- [61] Gomez-Casanovas E, Sanmarti R, Sole M, Cañete JD, Muñoz-Gómez J. The clinical significance of amyloid fat deposit in rheumatoid arthritis. A systemic long-term follow up study using abdominal fat aspiration. Arthritis Rheum. 2001;44(1) 66-72.
- [62] Hachulla E, Janin A, Flipo RM, Saïle R, Facon T, Bataille D, Vanhille P, Hatron PY, Devulder B, Duquesnoy B. Labial salivary gland biopsy is a reliable test for the diag-

no tol

[63] Ta M. loi

[64] Fa 19

[65] Rc sis

[66] M 45

[67] Li sis

[68] D<sup>-</sup> pl 31

[69] M aı 21

[70] T g: 20

[71] Ii

[72] C ti

> [73] K fï

> [74] B

[75] k r

I

eckerman nese and 1

n uncom-

ui Y, Shiromic evisystemic

Y, Kama-: position yloidosis.

F. SAA1 rith rheu-

ikano M, rotein in l0) 1728–

roperties

actor for

Lab Sci.

rescence

the amy-

of the se-

e clinical term fol--72.

itron PY, the diag-

- nosis of primary and secondary amyloidosis. A prospective clinical and immunohistologic study in 59 patients. Arthritis Rheum. 1993;36(5) 691-697.
- [63] Tada S, Iida M, Iwashita A, Matsui T, Fuchigami T, Yamamoto T, Yao T, Fujishima M. Endoscopic and biopsy findings of the upper digestive tract in patients with amyloidosis. Gastrointest Endosc. 1990;36(1) 10-14.
- [64] Falk RH, Comenzo RL, Skinner M. The systemic amyloidoses. N Engl J Med. 1997;337(13) 898-909.
- [65] Rocken C, Shakespeare A. Pathology, diagnosis and pathogenesis of AA amyloidosis. Virchows Arch. 2002;440(2) 111-122.
- [66] Murakami T, Yi S. Amyloidosis and hepatic amyloidosis. Nippon Rinsho. 1993;51(2) 453-457.
- [67] Libbey CA, Skinner M, Cohen AS. Use of abdominal fat tissue aspirate in the diagnosis. Arch Intern Med 1983;143(8) 1549-1552.
- [68] Dubrey SW, Cha K, Simms RW, Skinner M, Falk RH. Electrocardiography and Doppler echocardiography in secondary (AA) amyloidosis. Am J Cardiol. 1996;77(4) 313-315.
- [69] Mcalpine JC, Bancroft JD. A histological study of hyaline deposits in laryngeal, aural, and nasal polyps and their differentiation from amyloid. J Clin Pathol. 1964;17:213– 219.
- [70] Takahashi T, Miura H, Matsu-ura Y, Iwana S, Maruyama R, Harada T. Urine cytology of localized primary amyloidosis of the ureter: a case report. Acta Cytol. 2005;49(3) 319–322.
- [71] Iijima S. Primary systemic amyloidosis: a unique case complaining of diffuse eyelid swelling and conjunctival involvement. J Dermatol. 1992;19(2) 113–118.
- [72] Getz MA, Kyle RA. Secondary systemic amyloidosis. Response and survival in 64 patients. Medicine (Baltimore). 1991;70(4) 246-256.
- [73] Klem PJ, Sorsa S, Happonen RP. Fine-needle aspiration biopsy from subcutaneous fat: an easy way to diagnose secondary amyloidosis. Scand J Rheumatol. 1987;16(6) 429-431.
- [74] Bogov B, Lubomirova M, and Kiperova B. Biopsy of subcutaneus fatty tissue for diagnosis of systemic amyloidosis. Hippokratia. 2008;12(4) 236–239.
- [75] Kuroda T, Tanabe N, Kobayashi D, Sato H, Wada Y, Murakami S, Nakano M, Narita I. Association between clinical parameters and amyloid-positive area in gastroduodenal biopsy in reactive amyloidosis associated with rheumatoid arthritis. Rheumatol Int. 2012;32(4):933-939.

- [76] Stiles KP, Yuan CM, Chung EM, Lyon RD, Lane JD, Abbott KC. Renal biopsy in high-risk patients with medical diseases of the kidney. Am J Kidney Dis. 2000;36(2) 419–433.
- [77] Stiller D, Katenkamp D, Thoss K. Staining mechanism of thioflavin T with special reference to the localization of amyloid. Acta Histochem. 1972;42(2) 234–245.
- [78] Nebut M, Hartmann L. Contribution of thioflavin T in the study of the early histologic lesions of experimental amyloidosis. Ann Biol Clin. 1966;24:1063–1079.
- [79] Rogers DR. Screening for amyloid with the thioflavin-T fluorescent method. Am J Clin Pathol. 1965;44:59–61.
- [80] Hazenberg BP, van Rijswijk MH, Piers DA, Lub-de Hooge MN, Vellenga E, Haagsma EB, Hawkins PN, Jager PL. Diagnostic performance of 123I- labeled serum amyloid P component scintigraphy in patients with amyloidosis. Am J Med. 2006;119(4) 355.e15-24.
- [81] Kuroda T, Tanabe N, Kobayashi D, Wada Y, Murakami S, Nakano M, Narita I. Significant association between renal function and area of amyloid deposition in kidney biopsy specimens in reactive amyloidosis associated with rheumatoid arthritis. Rheumatol Int. 2012;32(10) 3155-3162
- [82] Kuroda T, Wada Y, Kobayashi D, Murakami S, Sakai T, Hirose S, Tanabe N, Saeki T, Nakano M, Narita I. Effective anti-TNF-a therapy can induce rapid resolution and sustained decrease of gastroduodenal mucosal amyloid deposits in reactive amyloidosis associated with rheumatoid arthritis. J Rheumatol. 2009;36(11) 2409-2415.
- [83] Yamada T, Okuda Y. AA amyloid quantification in biopsy samples from the stomach Ann Clin Labo Sci. 2012;42(1) 301-304.
- [84] Hazenberg BP, Bijzet J, Limburg PC, Skinner M, Hawkins PN, Butrimiene I, Livneh A, Lesnyak O, Nasonov EL, Filipowicz-Sosnowska A, Gül A, Merlini G, Wiland P, Ozdogan H, Gorevic PD, Maïz HB, Benson MD, Direskeneli H, Kaarela K, Garceau D, Hauck W, Van Rijswijk MH. Diagnostic performance of amyloid A protein quantification in fat tissue of patients with clinical AA amyloidosis. Amyloid J Prot Fold Dis 2007; 14(1) 133-140.
- [85] Kuroda T, Tanabe N, Harada T, Murakami S, Hasegawa H, Sakatsume M, Nakano M, Gejyo F. Long-term mortality outcome in patients with reactive amyloidosis associated with rheumatoid arthritis. Clin Rheumatol. 2006;25(4) 498-505.
- [86] van Gameren II, Hazenberg BP, Bijzet J, Haagsma EB, Vellenga E, Posthumus MD, Jager PL, van Rijswijk MH. Amyloid load in fat tissue reflects disease severity and predicts survival in amyloidosis. Arthritis Care Res (Hoboken). 2010;62(3):296-301.
- [87] Nakano M, Ueno M, Nishi S, Shimada H, Hasegawa H, Watanabe T, Kuroda T, Sato T, Maruyama Y, Arakawa M. Analysis of renal pathology and drug history in 158 Japanese patients with rheumatoid arthritis. Clin Nephrol. 1998;50(3) 154–160.

- [88] Na in 17
- [89] Ni Ni
- [90] Fa th 13
- [91] Utir si:
- [92] Se te Pa
- [93] El te
- [94] Ti ti tv
- [95] K F tl

7:

li

li

- [96] E
- [97] F F
  - [98] F k
- [99] F E
- [100] I c (

biopsy in 2000;36(2)

pecial ref-

histolog-

od. Am J

Haagsma myloid P 106;119(4)

ita I. Sign kidney arthritis.

, Saeki T, ition and amyloi-15.

stomach

I, Livneh Viland P, Garceau n quanti-'rot Fold

Nakano osis asso-

nus MD, erity and 6-301.

a T, Sato ry in 158 0.

- [88] Nagata M, Shimokama T, Harada A, Koyama A, Watanabe T. Glomerular crescents in renal amyloidosis: an epiphenomenon or distinct pathology? Pathol Int. 2001;51(3) 179-186.
- [89] Nishi S, Alchi B, Imai N, Gejyo F. New advances in renal amyloidosis. Clin Exp Nephrol. 2008;12(2) 93–101.
- [90] Falck HM, Törnroth T, Wegelius O. Predominantly vascular amyloid deposition in the kidney in patients with minimal or no proteinuria. Clin Nephrol. 1983; 19(3) 137-142.
- [91] Uda H, Yokota A, Kobayashi K, Miyake T, Fushimi H, Maeda A, Saiki O. Two distinct clinical courses of renal involvement in rheumatoid patients with AA amyloidosis. J Rheumatol. 2006; 33(8) 1482-1487.
- [92] Sen S, Sarsik B. A proposed histopathologic classification, scoring, and grading system for renal amyloidosis: standardization of renal amyloid biopsy report. Arch Pathol Lab Med. 2010;134(4):532-544.
- [93] Ebert EC, Nagar M. Gastrointestinal manifestations of amyloidosis. Am J Gastroenterol. 2008;103(3) 776-787.
- [94] Tada S, Iida M, Yao T, Kawakubo K, Yao T, Okada M, Fujishima M. Endoscopic features in amyloidosis of the small intestine: clinical and morphologic differences between chemical types of amyloid protein. Gastrointest Endosc. 1994;40(1) 45-50.
- [95] Kuroda T, Sato H, Hasegawa H, Wada Y, Murakami S, Saeki T, Nakano M, Narita I. Fatal acute pancreatitis associated with reactive AA amyloidosis in rheumatoid arthritis with end-stage renal disease: a report of three cases. Intern Med. 2011;50(7) 739-744.
- [96] Ebert EC, Hagspiel KD. Gastrointestinal and hepatic manifestations of rheumatoid arthritis. Dig Dis Sci. 2011;56(2) 295–302.
- [97] Feng D, Edwards W, Oh J, Chandrasekaran K, Grogan M, Martinez M, Syed I, Hughes D, Lust J, Jaffe A, Gertz M, Klarich K. Intracardiac Thrombosis and embolism in patients with cardiac amyloidosis Circulation. 2007;116(21) 2420-2426.
- [98] Feng D, Syed I, Martinez M, Oh J, Jaffe A, Grogan M, Edwards W, Gertz M, Klarich K. Intracardiac thrombosis and anticoagulation therapy in cardiac amyloidosis Circulation. 2009;119(18) 2490-2497.
- [99] Hazenberg BP, van Rijswijk MH. Clinical and therapeutic aspects of AA amyloidosis. Bailliere's Clin Rheumatol. 1994; 8(3) 661-690.
- [100] Lachmann HJ, Goodman HJB, Gallimore J et al. Characteristic and clinical outcome on 340 patients with systemic AA amyloidosis. In Grateau G, Kyle RA, Skinner M (eds) Amyloid and Amyloidosis:10th International Symposium on Amyloidosis. Tours, France, 2004,173–175.

- [101] Kanoh T, Shimada H, Uchino H, Matsumura K. Amyloid goiter with hypothyroidism. Arch Pathol Lab Med. 1989;113(5) 542-544.
- [102] Gillmore JD, Lovat LB, Persey MR, Pepys MB, Hawkins PN. Amyloid load and clinical outcome in AA amyloidosis in relation to circulating concentration of serum amyloid A protein. Lancet. 2001;358(9275) 24-29.
- [103] Gottenberg JE, Merle-Vincent F, Bentaberry F, Allanore Y, Berenbaum F, Fautrel B, Combe B, Durbach A, Sibilia J, Dougados M, Mariette X. Anti-tumor necrosis factor alpha therapy in fifteen patients with AA amyloidosis secondary to inflammatory arthritides: a followup report of tolerability and efficacy. Arthritis Rheum. 2003;48(7) 2019-2024.
- [104] Chevrel G, Jenvrin C, McGregor B, Miossec P. Renal type AA amyloidosis associated with rheumatoid arthritis: a cohort study showing improved survival on treatment with pulse cyclophosphamide. Rheumatology (Oxford). 2001; 40(7) 821-825.
- [105] Nakamura T, Yamamura Y, Tomoda K, Tsukano M, Shono M, Baba S. Efficacy of cyclophosphamide combined with prednisolone in patients with AA amyloidosis secondary to rheumatoid arthritis. Clin Rheumatol 2003; 22(6) 371-375.
- [106] Kisilevsky R, Lemieux LJ, Fraser PE, Kong X, Hultin PG, Szarek WA. Arresting amyloidosis in vivo using small-molecule anionic sulphonates or sulphates: implications for Alzheimer's disease. Nat Med. 1995;1(2) 143-148.
- [107] Dember LM, Hawkins PN, Hazenberg BP, Gorevic PD, Merlini G, Butrimiene I, Livneh A, Lesnyak O, Puéchal X, Lachmann HJ, Obici L, Balshaw R, Garceau D, Hauck W, Skinner M; Eprodisate for AA Amyloidosis Trial Group. Eprodisate for the treatment of renal disease in AA amyloidosis. N Engl J Med. 2007;356(23) 2349–2360.
- [108] Moriguchi M, Terai C, Koseki Y, Uesato M, Kamatani M. Renal function estimated from serum creatinine is overestimated in patients with rheumatoid arthritis because of their muscle atrophy. Mod Rheumatol. 2000;10:230–234.
- [109] Sato H, Kuroda T, Tanabe N, jiro J, Wada Y, Murakami S, Sakatsume M, Nakano M, Gejyo F. Cystatin C is a sensitive marker for detecting a reduced glomerular filtration rate when assessing chronic kidney disease in patients with rheumatoid arthritis and secondary amyloidosis. Scand J Rheumatol. 2010;39(1) 33-37.
- [110] Kuroda T, Tanabe N, Sato H, Ajiro J, Wada Y, Murakami S, Hasegawa H, Sakatsume M, Nakano M, Gejyo F. Outcome of patients with reactive amyloidosis associated with rheumatoid arthritis in dialysis treatment. Rheumatol Int 2006;26(12) 1147–1153.
- [111] Hezemans RL, Krediet RT, Arisz L. Dialysis treatment in patients with rheumatoid arthritis. Neth J Med.1995;47(1) 6-11.
- [112] Kuroda T, Tanabe N, Kobayashi D, Sato H, Wada Y, Murakami S, Sakatsume M, Nakano M, Narita I. Programmed initiation of hemodialysis for systemic amyloidosis patients associated with rheumatoid arthritis. Rheumatol Int. 2011;31(9) 1177-82.

[113] M. in 19

[114] Ho

[115] va id

[116] O. ci. A

[117] K ki tr

[118] N

aı

[119] W ta

[120] N li

2

tı

c

ſ

n [121] S }

[122] N

[123] Î

. ,

[124] `

thyroid-

nd clinim amy-

utrel B, s factor

tory ar-03;48(7)

ociated. atment

y of cysis sec-

ig amyications

. I, Liv-Hauck e treat-

imated ecause

ano M, ltration tis and

atsume ociated <sup>7</sup>-1153.

matoid

M. Naoidosis

- [113] Martinez-Vea A, García C, Carreras M, Revert L, Oliver JA. End-stage renal disease in systemic amyloidosis: clinical course and outcome on dialysis. Am J Nephrol. 1990;10(4) 283-289.
- [114] Heering P, Hetzel R, Grabensee B, Opelz G. Renal transplantation in secondary systemic amyloidosis. Clin Transplant. 1998;12(3) 159-164.
- [115] van Rijswijk MH, Ruinen L, Donker AJ, de Blécourt JJ, Mandema E. Dimethyl sulfoxide in the treatment of AA amyloidosis. Ann N Y Acad Sci. 1983;411:67-83.
- [116] Okuda Y, Takasugi K. Successful use of a humanized anti-interleukin-6 antibody, tocilizumab, to treat amyloid A amyloidosis complicating juvenile idiopathic arthritis. Arthritis Rheum. 2006;54(9) 2997-3000.
- [117] Kuroda T, Otaki Y, Sato H, Fujimura T, Nakatsue T, Murakami S, Sakatsume M, Nakano M, Gejyo F. Improvement of renal function and gastrointestinal amyloidosis treated with Infliximab in a patient with AA amyloidosis associated with rheumatoid arthritis. Rheumatol Int. 2008;28(11) 1155-1159.
- [118] Nakamura T, Higashi S, Tomoda K, Tsukano M, Shono M. Etanercept can induce resolution of renal deterioration in patients with amyloid A amyloidosis secondary to rheumatoid arthritis. Clin Rheumatol. 2010;29(12) 1395-1401.
- [119] Wada Y, Kobayashi D, Murakami S, Oda M, Hanawa H, Kuroda T, Nakano M, Narita I. Cardiac AA amyloidosis in a patient with rheumatoid arthritis and systemic sclerosis – the therapeutic potential of biologic reagents. Letter. Scand J Rheumatol. 2011;40(5) 402-404.
- [120] Mann DL, McMurray JJ, Packer M, Swedberg K, Borer JS, Colucci WS, Djian J, Drexler H, Feldman A, Kober L, Krum H, Liu P, Nieminen M, Tavazzi L, van Veldhuisen DJ, Waldenstrom A, Warren M, Westheim A, Zannad F, Fleming T. Targeted anticytokine therapy in patients with chronic heart failure: results of the Randomized Etanercept Worldwide Evaluation (RENEWAL). Circulation. 2004;109(13) 1594-1602.
- [121] Sato H, Sakai T, Sugaya T, Otaki Y, Aoki K, Ishii K, Horizono H, Otani H, Abe A, Yamada N, Ishikawa H, Nakazono K, Murasawa A, Gejyo F. Tocilizumab dramatically ameliorated life-threatening diarrhea due to secondary amyloidosis associated with rheumatoid arthritis. Clin Rheumatol. 2009;28(9) 1113-1116.
- [122] Migita K, Koga T, Komori A, Torigoshi T, Maeda Y, Izumi Y, Sato J, Jiuchi Y, Miyashita T, Yamasaki S, Kawakami A, Nakamura M, Motokawa S, Ishibashi H. Influence of Janus kinase inhibition on interleukin 6-mediated induction of acute-phase serum amyloid A in rheumatoid synovium. J Rheumatol. 2011;38(11) 2309-2317.
- [123] Narváez J, Hernández MV, Ruiz JM, Vaquero CG, Juanola X, Nollaa JM. Rituximab therapy for AA-amyloidosis secondary to rheumatoid arthritis. Joint Bone Spine. 2011;78(1) 101-103.
- [124] Yeo W, Johnson PJ. Diagnosis, prevention and management of hepatitis B virus reactivation during anticancer therapy. Hepatology 2006;43(2) 209-220.

- [125] Hui CK, Cheung WW, Zhang HY, Au WY, Yueng YH, Leung AY, Leung N, Luk JM, Lie AK, Kwong YL, Liang R, Lau GK. Kinetics and risk of de novo hepatitis B infection in HBsAg- negative patients undergoing cytotoxic chemotherapy. Gastroenterology. 2006;131(1) 59-68.
- [126] Kuroda T, Kobayashi D, Sato H, et al. Effect of etanercept and entecavil in a patient with rheumatoid arthritis who is a hepatitis B carrier: A review of the literature. Rheumatol Int. 2012;32(4) 1059-1063.
- [127] Kishida D, Okuda Y, Onishi M, Takebayashi M, Matoba K, Jouyama K, Yamada A, Sawada N, Mokuda S, Takasugi K. Successful tocilizumab treatment in a patient with adult-onset Still's disease complicated by chronic active hepatitis B and amyloid A amyloidosis. Mod Rheumatol. 2011;21(2) 215-218.
- [128] van Gameren II, Hazenberg BP, Bijzet J, Haagsma EB, Vellenga E, Posthumus MD, Jager PL, van Rijswijk MH. Amyloid load in fat tissue reflects disease severity and predicts survival in amyloidosis. Artritis Care Res (Hoboken). 2010;62(3) 296-301.
- [129] Suzuki A, Ohosone Y, Obana M, Mita S, Matsuoka Y, Irimajiri S, Fukuda J. Cause of death in 81 autopsied patients with rheumatoid arthritis. J Rheumatol. 1994;21(1) 33–36.
- [130] Joss N, McLaughlin K, Simpson K, Boulton-Jones JM. Presentation, survival and prognostic markers in AA amyloidosis. QJM. 2000;93(8) 535–542.
- [131] Mori S, Sugimoto M. Pneumocystis jirovecii infection: an emerging threat to patients with rheumatoid arthritis. Rheumatology (Oxford). 2012 Sep 22, doi:10.1093/rheumatology/kes244.
- [132] Bergesio F, Ciciani AM, Manganaro M, Palladini G, Santostefano M, Brugnano R, Di Palma AM, Gallo M, Rosati A, Tosi PL, Salvadori M; Immunopathology Group of the Italian Society of Nephrology. Renal involvement in systemic amyloidosis: an Italian collaborative study on survival and renal outcome. Nephrol Dial Transplant. 2008;23(3) 941-951.
- [133] Bollée G, Guery B, Joly D, Snanoudj R, Terrier B, Allouache M, Mercadal L, Peraldi MN, Viron B, Fumeron C, Elie C, Fakhouri F. Presentation and outcome of patients with systemic amyloidosis undergoing dialysis. Clin J Am Soc Nephrol. 2008;3(2) 375-381.
- [134] Shah KB, Inoue Y, Mehra MR. Amyloidosis and the heart. Arch Intern Med 2006; 166(17) 1805-1813.
- [135] Falk RH. Diagnosis and management of the cardiac amyloidoses. Circulation. 2005; 112(13) 2047-2060.

# Thera Amyl

Tadash

Additiona

http://dx.

## 1. Intro

Amyloic sition of loidosis protein complication indeed, An extraing disocirculate ondary lar disea pathologamyloic

With ne and inflommen tional c Early d vanced sis causeycloph and an amyloid



#### **Amyloidosis**

http://dx.doi.org/10.5772/46140 Edited by Dali Feng

#### **Contributors**

Suguru Yamamoto, Junichiro Kazama, Hiroki Maruyama, Ichiei Narita, Jozélio de Carvalho, Tadashi Nakamura, Takeshi Kuroda, Keisuke Hagihara, Syota Kagawa, Junsuke Arimitsu, Yuki Kishida, Hesam Hashemian, Sudhir Kushwaha, Maarit Tanskanen, Fernando L Palhano, Dali Feng

#### **Published by InTech**

Janeza Trdine 9, 51000 Rijeka, Croatia

#### Copyright © 2013 InTech

All chapters are Open Access distributed under the Creative Commons Attribution 3.0 license, which allows users to download, copy and build upon published articles even for commercial purposes, as long as the author and publisher are properly credited, which ensures maximum dissemination and a wider impact of our publications. However, users who aim to disseminate and distribute copies of this book as a whole must not seek monetary compensation for such service (excluded InTech representatives and agreed collaborations). After this work has been published by InTech, authors have the right to republish it, in whole or part, in any publication of which they are the author, and to make other personal use of the work. Any republication, referencing or personal use of the work must explicitly identify the original source.

#### Notice

Statements and opinions expressed in the chapters are these of the individual contributors and not necessarily those of the editors or publisher. No responsibility is accepted for the accuracy of information contained in the published chapters. The publisher assumes no responsibility for any damage or injury to persons or property arising out of the use of any materials, instructions, methods or ideas contained in the book.

Publishing Process Manager Iva Simcic Technical Editor InTech DTP team Cover InTech Design team

First published June, 2013 Printed in Croatia

A free online edition of this book is available at www.intechopen.com Additional hard copies can be obtained from orders@intechopen.com

Amyloidosis, Edited by Dali Feng p. cm. ISBN 978-953-51-1100-9